Case Report

Catastrophic antiphospholipid syndrome - A case report

Ranjitha Namathabad^{1*}, E.A. Ashok Kumar²

¹Post Graduate, ²Professor

Department of Medicine, MNR Medical College and Hospital, Fasalwadi, Sangareddy, Medak,

Telangana, India

*Corresponding author email: dr.ranjithaa@yahoo.in



International Archives of Integrated Medicine, Vol. 3, Issue 4, April, 2016.

Copy right © 2016, IAIM, All Rights Reserved.

Available online at http://iaimjournal.com/

ISSN: 2394-0026 (P) ISSN: 2394-0034 (O)

Received on: 21-03-2016 **Accepted on:** 01-04-2016

Source of support: Nil Conflict of interest: None declared.

How to cite this article: Namathabad R, E.A. Ashok Kumar. Catastrophic antiphospholipid syndrome - A case report. IAIM, 2016; 3(4): 196-207.

Abstract

Catastrophic antiphospholipid syndrome (CAPS) is a rare, potentially life-threatening condition, acute in onset, characterized by diffuse vascular thrombosis, leading to multiple organ failure in a short period of time in the presence of positive antiphospholipid antibodies (aPL). Lupus anticoagulant and anticardiolipin antibodies are the predominant antibodies associated with CAPS. Treatment options for CAPS include anticoagulation, steroids, plasma exchange, cyclophosphamide therapy, and intravenous immunoglobulin therapy. The high rate of mortality warrants greater awareness among clinicians for early diagnosis and treatment of CAPS. In this case report, 30-year-old post-partum female presented with progressive weakness, shortness of breath of grade IV and swelling of all the four limbs of 15 days duration with an episode of seizure. Investigations revealed MRV - cortical sinus venous thrombosis (CSVT) of transverse and sigmoid sinus, Raised anti-ds DNA anticardiolipin and lupus anticoagulant, 24 hour urinary proteins – 540 mg/day indicating clinical lupus nephritis. Weakness of all the limbs with areflexia indicated acute inflammatory demyelinating polyneuropathy (AIDP). 2D echocardiography- post partum dilated cardiomyopathy (DCMP).

Key words

Catastrophic antiphospholipid syndrome, Cortical sinus venous thrombosis (CSVT), Acute inflammatory demyelinating polyneuropathy (AIDP), Lupus nephritis.

Introduction

The antiphospholipid syndrome (APS) is a systemic autoimmune disease characterised by the occurrence of the arterial and venous thrombosis and/or obstetric complications (miscarriage, fetal death in utero) associated with the presence of antiphospholipid antibodies [1]. The catastrophic antiphospholipid syndrome (CAPS) is most severe manifestation of antiphospholipid syndrome, and is characterised by the occurrence of thrombosis in multiple organs over a short period of time [2]. CAPS is rare, affecting less than 1% of patients with APS.

Case report

A 30 year old female, primi, delivered a 3 kg full term live male baby by normal vaginal delivery in a hospital one month ago. Pregnancy and delivery was uneventful. She presented with weakness of all the four limbs of 15days duration, swelling of upper and lower limbs 2 days duration.

Patient was apparently asymptomatic 15 days prior to the admission. Then she developed difficulty in walking, weakness progressed to the upper limbs, history of tingling and numbness was present. Patient had 3 episodes of seizures after admission. No history of urinary/bowel disturbances. No history of trauma. No history suggestive of cranial nerve involvement. No history of root pains. No history of fever, cough, cold. No history of vomiting, diarrhoea, abdominal pain. No history of hypertension, diabetes, bronchial asthma, epilepsy. No history of pre eclampsia, eclampsia.

On examination, patient was conscious, coherent, cooperative, afebrile, JVP was not raised. PR-84/min, BP-180/130 mmHg, RR- 36/min was present. No pallor, no icterus, no cyanosis, no clubbing, no lymphadenopathy. Bilateral pedal edema was present. Cardio Vascular System examination showed Apex –in 5th intercostals space, forcible. S1, S2 heard, S3 present, no murmur. Respiratory System was normal, RR-36/min. Per abdomen- soft, non tender, no

hepato-splenomegaly. CNS: higher mental functions normal, cranial nerves normal, Motor system- power decreased (3/5) in all the four limbs. Sensory system was normal. Reflexes- all deep tendon reflexes lost. Plantars- not-elicitable. Fundus examination- both eyes normal.

On investigations, complete blood picture revealed: Hb%-11.7 gm/dl; WBC-8,800cells/cumm; platelets-3,68,000 cells/cumm, blood urea- 21 mg/dl; serum creatinine- 1.0 mg/dl. Serum electrolytes: Serum sodium- 132 mmol/lit, serum potassium- 3.2 mmol/lit, serum chloride-101 mmol/lit. Complete urine examination: 24 hour urinary proteins-540 mg/day (urine albumin was negative during delivery). Ultrasound abdomen showed Right Kidney - 9.5 x 4.5cm, Left Kidney 9.3 X 4.2. Chest x ray, revealed Cardiomegaly.(Figure - 1) ECG revealed left axis deviation with left ventricular hypertrophy, T-wave inversions in lead L 1, L 2, avF,V2 to V6; Deep Q waves in V2, V3. (Figure - 2), Anti cardiolipin antibodies-IgM 17 mpl (<12.5mpl), IgG 20 mpl (<15gpl), IgA 22 apl (<12apl) . Lupus anticoagulant- 50 seconds (28-40sec). Anti ds DNA- 300 IU/ml (N - 0-200 IU/ml). MRI- empty delta sign (Figure -3). MR Venogram shows thrombosis of right transverse and sigmoid sinuses. (Figure - 4)

Figure -1: Chest X- ray shows cardiomegaly.

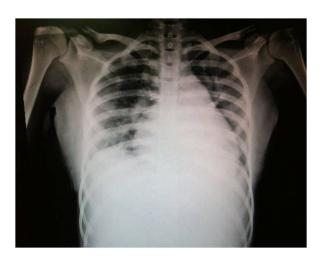

Based on history, clinical examination and investigations patient was diagnosed as a case of

catastrophic anti phospholipid syndrome. Patient Had, CSVT, AIDP, Lupus Nephritis, Hypertension. Patient was treated with Inj. Solumedrol-1 gm iv OD -5 days Followed by Tab. Prednisolone-20 mg TID, Tab Nicardia retard 10 mg TID, Inj. Ampicillin 500 mg iv QID, Inj. Amikacin 500 mg iv BD, Inj. Metrogyl 500 mg iv TID, Inj. Optineuron 1 amp iv OD, I.V. Fluids.

<u>Figure – 2</u>: ECG shows -LAD+, LVH+ with T wave inversions in L1, L2, L3, AVL.

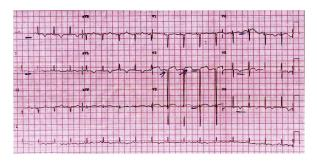

Figure – 3: MRI Brain shows empty delta sign.

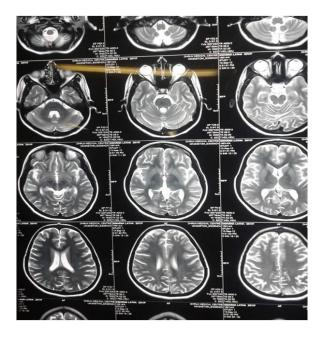

Discussion

CAPS is a special form of APS described for the first time by Asherson in 1992 [4]. This rare condition affects less than 1% of patients with APS. An international registry has been established in the year 2000, which lists all reported cases [5, 6]. The classification criteria

for a CAPS diagnosis have recently been revised [2, 7]. Diagnosis of "definite CAPS" is made in case of symptoms involving at least three organs or systems, appearing or constituting in less than a week, in the presence of antiphospholipid antibodies (lupus anticoagulant, anticardiolipin antibodies, anti-beta2GP1 antibodies, controlled at least 12 weeks after the initial diagnosis, with histological confirmation of microcirculatory thrombosis (Table - 1). Several patients are classified as "probable CAPS". This is most often due to a lack of histological evidence [6, 8], because of threatening thrombocytopenia, or anticoagulation that precludes biopsy sampling. In some cases, diagnosis is also missed. Diagnostic algorithms based on these criteria have recently been proposed [7] (Algorithm – A, B, and C).

<u>Figure – 4</u>: MR Venogram shows Thrombosis of RT transverse and sigmoid sinuses.

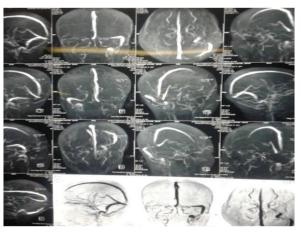

CAPS is a disease of young females, with a mean age of 37 ± 14 years. The sex ratio is 2.4/1 [5]. Some pediatric cases have also been reported in the literature. CAPS is found in patients with primary APS (46%), or associated to systemic lupus erythematosus (SLE) (40%). It has been described as appearing denovo in 46% of cases that is without any thrombotic history [9]. A precipitant factor is found in 53% of cases, including infection (22%), surgery (10%), withdrawal or sub-therapeutic anticoagulation therapy (8%), pregnancy (7%), medications (mainly estrogen and/or progesterone) (7%),

neoplasm (5%), or lupus flare (3%). This last entity associates weakness, fever, pain, nausea, dyspnea, or hematuria. CAPS pathophysiology is complex and not fully understood [10]. Some viral or bacterial peptide sequences would present a structural homology with the beta2glycoprotein I (beta2-GPI), and would be recognized by anti-beta2GPI antibodies. Endothelial cells are activated by anti-beta2GPI through the toll-like receptor 4, resulting in the excessive production of cytokines (TNF-alpha, interleukin-6, and macrophage inhibitory factor). This would result in a systemic inflammatory response syndrome (SIRS), and in

acquisition of a procoagulant prothrombotic endothelial phenotype, with increased synthesis and / or expression of tissue factor. The clinical manifestations are related to microcirculatory thrombosis and SIRS. The most common symptoms [5] involve the kidney, the lung, the central nervous system (CNS) and circulation (Table - 2). Renal involvement is present in 71% of patients [6]. It results from an acute vascular nephropathy, with severe or malignant hypertension, moderate proteinuria, hematuria, and some- times acute renal failure. Renal biopsy can be performed through a jugular route without interruption of anticoagulation.

Table – 1: Classification criteria for CAPS [6].

Criteria 1	Involvement of at least three organs, systems and/or tissues* (hematologic manifestations					
	excepted)					
Criteria 2	Development of manifestations simultaneously or in less than a week					
Criteria 3	Confirmation by histopathology of small vessel occlusion in at least one organ or tissue					
Criteria 4	Laboratory confirmation of the presence of antiphospholipid antibodies					
Classification [6]						
Definite CAPS		All criteria				
Probable CAPS		Criteria 2, 3 and 4 but involvement of only 2 organs, systems or tissues				
		Criteria 1, 2 and 3, but absence of laboratory confirmation at least 12 weeks apart				
		due to the early death of a patient never previously tested for aPL prior to CAPS				
		Criteria 1, 2 and 4				
		Criteria 1, 3 and 4 and the development of a 3d event in more than a week but less				
		than a month, despite anticoagulation				
Laboratory criteria for aPL confirmation (2 positive tests at least 12 weeks apart)						
		Positive lupus anticoagulant : DRVVT and sensible aPTT [14]				
		Positive anticardiolipin antibodies (IgG and/or IgM)				
		Positive anti-beta2GP1 antibodies (IgG and/or IgM)				

aPTT: activated partial thromboplastin time. DRVVT: Dilute Russell's viper venom time. *Renal involvement: rise of serum creatinine by 50%, severe systemic hypertension (> 180/100 mmHg) and/or proteinuria (> 500 mg/day)

Histology reveals organized thrombi, like in other thrombotic microangiopathies [11]. Pulmonary involvement is found in 64% of cases. It can manifest as an acute respiratory distress syndrome (ARDS), and more rarely as pulmonary embolism (15%). Its mechanisms often mix microcirculatory thrombosis, SIRS,

causal infection, and left ventricular failure. Pulmonary histopathologic examination, which is rarely attempted because of the bleeding risks, reveals lesions of thrombotic microangiopathy, and diffuse alveolar hemorrhage. CNS impairment is also common (62%). It can manifest as consciousness alteration, confusion

or neurological deficit. It is related to diffuse brain ischemia or stroke [12]. Malignant hypertension can also lead to a posterior reversible encephalopathy (PRES). Cardiac involvement is present in 51% of cases. Heart failure can be due to a microcirculatory diffuse disease, valvular dysfunction, either mitral or aortic, or to pericardial effusion. Myocardial infarction occurs in 25% of cases. Histology consists of microcirculatory thrombotic lesions, and, more rarely, of valvular lesions or intracavitary thrombus. Skin involvement is observed in 50% of cases. Manifestations are variable, mainly including ischemic necrosis of the extremities, livedo racemosa [13] or subungual hemorrhages flames [2, 12]. Skin biopsy can be performed easily in order to prove microvascular damage. Liver damage is found in of cases. It is linked to hepatic microvascular ischemia, which results in

biological cytolysis. Liver failure can be related to an ischemic hepatitis due to thrombosis of large hepatic arteries, or to the occurrence of a Budd-Chiari syndrome characterized by the occlusion the hepatic of veins [12]. Gastrointestinal involvement is observed in 23% of cases. It can manifest as ischemic abdominal pain, acalculous cholecystitis, or pancreatitis [14, 15]. Splenic rupture is a rare but dreadful complication [16]. Adrenal disease is rare (13%) and consists of hypotension, abdominal or back electrolyte disorders hyponatremia, and hyperkaliemia. It is also often associated hypoglycemia. to Adrenal insufficiency is related to adrenal infarction or hemorrhage. Other organs may even be more rarely affected. Testicular or ovarian infarction, prostate necrosis, bone marrow infarction esophageal rupture, giant gastric ulcer, or colonic ulcer has been reported.



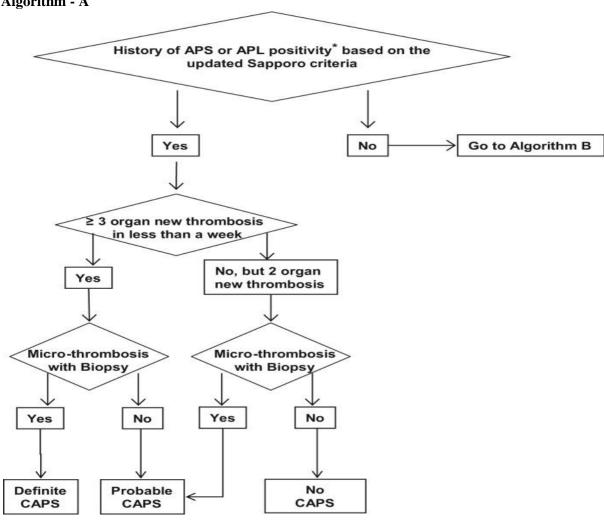

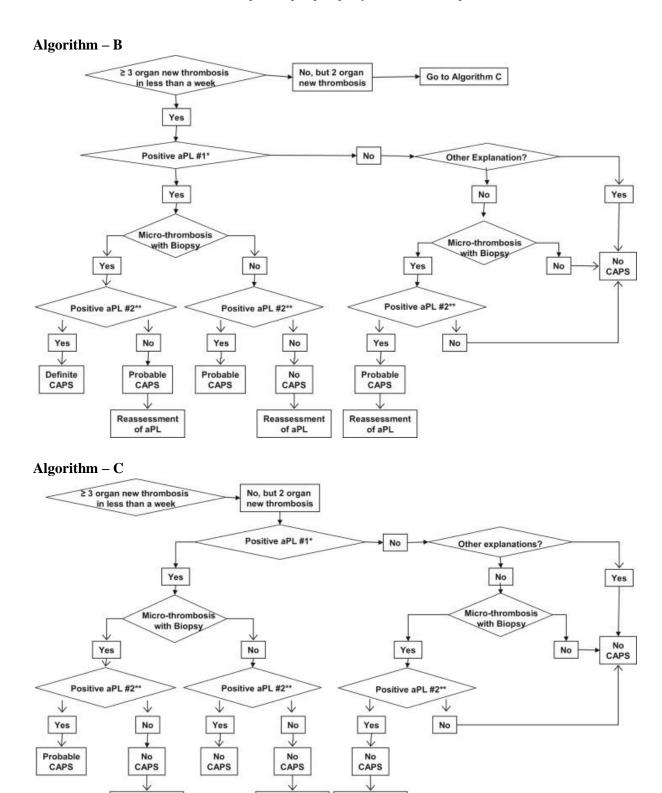

Reassessment

of aPL

Reassessment

of aPL

Specific laboratory tests can confirm the diagnosis of CAPS [11]. Lupus anticoagulant, evidenced through DRVVT and a sensible activated partial thromboplastin time (aPTT) [17] is positive in 82% of cases. Antiphospholipid antibodies (aPL) include anticardiolipin (IgG

Reassessment

of aPL

and/or IgM), and anti-beta2G- PI antibodies (IgG and/or IgM). They are found in 83% of cases. Since immunological tests are not available in an emergency setting, research of aPL should not delay management. Thrombocytopenia with platelet counts of less than 100,000 /mm3 is

found in 46% of cases [6, 12]. Hemolytic anemia is observed in 35% of cases, sometimes with schistocytes (16%) or biological signs of disseminated intravascular coagulation (DIC) (15%). Antinuclear antibodies can be found in 66% of cases [12], reflecting an underlying lupus. Useful laboratory tests in the differential diagnosis of multi-organ thrombotic diseases are summarized in Table - 3. The main differential diagnosis for **CAPS** are thrombotic microangiopathies, especially primary APS with deficits in ADAMTS13 [18], heparin induced thrombocytopenia [19], endocarditis, left atrium myxoma, and HELLP syndrome (Hemolysis, Elevated Liver enzymes, Low Platelet count). Infection may cause transient appearance of nonthrombogenic aPL [20]. The prospective study by Wenzel, et al. [21] showed that, during a prolonged ICU stay, a lupus anticoagulant may appear in more than half of the patients, within an average delay of 13 days. This finding was not associated with the reason for an admission to the ICU, but correlated well with the

occurrence of sepsis, or the need for treatment with catecholamine. It was not the cause of any thromboembolic event, and aPL tended to disappear from the blood of most surviving patients within 4 weeks. Anticoagulation therapy may also cause a false positive or false negative lupus anticoagulant [22]. The overall mortality of CAPS is important [12, 23] but currently tends to with improved early detection. Mortality rate is now estimated to be 30% [24, 25]. Main causes of mortality are cardiac complications (14.1%), infections (14.1%), and stroke (13.3%). Prognostic factors associated with higher mortality are age over 36, SLE, pulmonary and renal involvement, positive antinuclear antibodies, and absence anticoagulation therapy. In patients who survived the initial CAPS event, new thrombotic episode may occur despite anticoagulation with VKA (34%), mostly during the perioperative course of surgery (40%). CAPS relapse frequency is low, and estimated to be around 3% [24, 25].

Table – 2: Clinical manifestations of CAPS.

System involved	Clinical symptoms
(frequency)	
Renal (71%)	Hypertension (mild to malignant) Proteinuria and microscopic hematuria
	Acute renal failure
	Renal vein thrombosis
	Renal infarction
Pulmonary (64%)	Acute respiratory distress syndrome (ARDS) Pulmonary embolism
CNS (62%)	Lack of awareness
	Confusion syndrome
	Neurologic deficit (stroke)
	Posterior reversible encephalopathy (PRES)
Cardiac (51%)	Cardiac failure
	Valvular dysfunction (mitral, aortic)
	Pericardial effusion
	Myocardial infarction
Skin (50%)	Ischemic necrosis of the extremities Livedo racemosa Subungual hemorrhages
	flames
Hepatic (30%)	Biological cytolysis by microvascular ischemia
Gastrointestinal	Ischemic abdominal pain Acalculous cholecystitis Pancreatitis Splenic rupture
(23%)	
Adrenal gland	Hypotension (atypical in CAPS) Abdominal or lumbar pains Electrolyte
(23%)	disorders

Table - 3: Differential diagnosis of multi-organ thrombotic disorders.

	CAPS	TTP	DIC
Thrombotic mechanisms	Antibody mediated	Antibody mediated	Sepsis, neoplasia,
	thrombosis	thrombosis	drug induced
Thrombotic site	Microvascular	microvascular	Microvascular
Haemorrhagic manifestations	-	<u>+</u>	+
Hematological manifestations			
Anemia	<u>±</u>	+	<u>±</u>
Schistocytes	<u>+</u>	++	<u>+</u>
Thrombocytopenia	<u>+</u>	++	+
Laboratory tests			
Prolonged PT	-	-	+
Prolonged aPTT/DRVVT	+if lupus anti coagulant	-	+
Low Fb	-	-	+
Positive FDP	<u>+</u>	-	+
Immunological tests			
Positive Apl	++	<u>+</u>	<u>+</u>

Treatment of CAPS is largely empirical, given the rarity of the syndrome. Current treatment guide- lines cannot be based on large prospective studies, but on case reports of successfully treated patients, and on data from International CAPS Registry. Early diagnosis and aggressive therapies are mandatory. Besides treating the trigger, including infection, specific treatment targets thrombosis and SIRS. Early anticoagulation is of utmost importance, regardless of the severity of thrombocytopenia [26]. Intravenous unfractionated heparin is usually preferred to low molecular weight heparin in case of renal failure. If the patient has a lupus anticoagulant, monitoring is based on heparin blood level instead of aPTT. Heparin is followed by VKA for an INR of approximately Corticosteroids inhibit aPL mediated thrombosis [6]. Some authors suggest very high doses (250)to 500 mg/day of methylprednisolone), before a relay with usual doses of 1 mg/Kg/day methylprednisolone equivalent. Duration depends on the clinical response. Plasma ex- changes complete the first line of treatment [27, 28]. They remove cytokines and aPL. Initial setting is once in a day, followed by 1 to 3 times a week when

clinical and biological remission has been obtained. Intravenous immunoglobulin (IVIG) are proposed instead of plasma exchanges in case of hemodynamic instability [29, 30], usually at a dose of 2 g/Kg in 4 to 5 days [6, 9]. Association of anticoagulation with corticosteroids and plasma exchanges give the highest recovery rate, attaining 77.8%. The combination of anticoagulation with corticosteroids and IVIG provides 69% of success [31]. Some treatments have a specific indication. Cyclophosphamide is indicated only in CAPS with SLE, particularly in the presence of lupus flare [3, 32]. Rituximab is a monoclonal antibody directed against the CD20 antigen present on the surface of B cells. Rituximab has been reported to be beneficial in the treatment of refractory cases [33, 34]. Recent results of a pilot study [35] and a recent analysis of the CAPS registry [36] confirm its interest in refractory CAPS. Rituximab recommended intravenous usual dose is 1 g, followed by a second administration fifteen days later. Other adjuvant therapies have been proposed, but are still poorly evaluated. Eculizumab is monoclonal antibody that inhibits terminal complement activation [37]. Other molecules affecting coagulation or fibrinolysis have been proposed [38]. Defibrotide is a DNA derivative that has an anticoagulant effect. Mechanisms of action include an ability to increase levels of prostaglandin I2, E2, and prostacyclin. This alters platelet activity, increases tissue plasminogen activator function, and decreases the activity of tissue plasminogen activator inhibitor. Ancrod is derived from the venom of the Malayan pit viper. Its anticoagulation effect is related to cleavage of circulating plasma fibrinogen, and the action of fibrinogen degradation products.

Conclusion

APS is a systemic autoimmune disease with both thrombotic and non thrombotic manifestations in which non-aPL thrombosis risk factors as well as the importance of the 'clinically significant' aPL profile should be kept in mind for diagnosis. CAPS is the most severe form of APS with multiple organ thromboses, usually accompanied by microthrombosis and hematologic manifestations. The clinical manifestations of may CAPS evolve gradually, commonly with overlapping other thrombotic microangiopathies, requiring a high index of clinical suspicion. it is critical to initiate the treatment urgently if the diagnosis of CAPS is suspected, even clinically without confirmatory aPL tests. Treatments may involve the following steps:

- Prevention includes the use of antibiotics for infection and parenteral anticoagulation for susceptible patients.
- Specific therapy includes the use of intravenous heparin and corticosteroids
 [1], and possibly plasma exchanges, intravenous immunoglobulin.
- Additional steps may have to be taken to manage circulatory problems, kidney failure, and respiratory distress.
- When maintaining survival of the disease treatments also include high doses of Rituxan (Rituximab) to maintain stability.

References

- Miyakis S., Lockshin M. D., Atsumi T., Branch D. W., Brey R. L., Cervera R., Derksen R. H., DE Groot P. G., Koike T., Meroni P. L., Reber G., Shoenfeld Y., Tincani A., Vlachoyiannopoulos P. G., Krilis S. A. International con-sensus an update of statement on classification criteria for definite antiphospholipid syndrome (APS), J. Thromb. Haemost., 2006; 4(2): 295-306.
- 2. Asherson R. A., Cervera R., de Groot P. G., Erkan D., Boffa M. C., Piette J. C., Khamashta M. A., Shoenfeld Y. Catastrophic Antiphospholipid Syndrome Registry Project Group, Catastrophic antiphospholipid syndrome: international consensus statement on classification criteria and treatment guidelines. LUPUS, 2003; 12: 530-4.
- 3. Houssiau F. A., Vasconcelos C., D'Cruz D., Sebastiani G. D., de Ramon Garrido E., Danieli M. G., Abramovicz D., Blockmans D., Cauli A., Direskeneli H., Galeazzi M., Gül A., Levy Y., Petera P., Popovic R., Petrovic R., Sinico R. A., Cattaneo R., Font J., Depresseux G., Cosyns J. P., Cervera R. The 10-year follow-up data of the Euro-Lupus Nephritis Trial comparing low-dose and high-dose intravenous cyclophosphamide. Ann. Rheum. Dis., 2010; 69(1): 61-4.
- 4. Asherson R. A. The catastrophic antiphospholipid syndrome. J. Rheumatol., 1992; 19(5): 508-12.
- 5. Cervera R., Bucciarelli S., Plasín M. A., Gómez-Puerta J. A., Plaza J., Pons-Estel G., Shoenfeld Y., Ingelmo M., Espinos Catastrophic G. Antiphospholipid Registry Project Syndrome (CAPS) Group (European Forum Antiphospholipid Antibodies), Catastrophic antiphospholipid syndrome (CAPS): descriptive analysis of a series of 280 patients from the "CAPS

- Registry". J. Auto Immun., 2009; 32: 240-5.
- 6. Cervera R. CAPS Registry Project Group, Catastrophic antiphospholipid syndrome (CAPS): update from the 'CAPS Registry'. LUPUS, 2010; 19: 412-8.
- 7. Erkan D., Espinosa G., Cervera R. Catastrophic antiphospholipid syndrome: updated diagnostic algorithms. Auto- Immun. Rev., 2010; 10: 74-9.
- 8. Cervera R., Font J., Gómez-Puerta J. A., Espinosa G., Cucho M., Bucciarelli S., Ramos-Casals M., Ingelmo M., Piette J. C., Shoenfeld Y., Asherson R. A. Catastrophic Antiphospholipid Syndrome Registry Project Group, Validation of the preliminary criteria for classification of catastrophic antiphospholipid syndrome. Ann. Rheum. Dis., 2005; 64: 1205-9.
- 9. Cervera R. Update on the diagnosis, treatment, and prognosis of the catastrophic antiphospholipid syndrome. Curr. Rheumatol. Rep., 2010; 12: 70-6.
- Pasquali J. L., Sibilia J., Poindron V., Korganow A. S., Soulas-Sprauel P., Martin T. Immunological aspects of the antiphospholipid syndrome. Rev. Med. Interne, 2012; 33(4): 189-93.
- Nochy D., Daugas E., Droz D., Beaufils H., Grünfeld J. P., Piette J. C., Bariety J., Hill G. The intrarenal vascular lesions associated with primary antiphospholipid syndrome. J. Am. Soc. Nephrol., 1999; 10: 507-18.
- 12. Bucciarelli S., Cervera R., Espinosa G., Gómez- Puerta J. A., Ramos-Casals M., Font J. Mortality in the catastrophic antiphospholipid syndrome: causes of death and prognostic factors. Autoimmun. Rev., 2006; 6: 72-5.
- 13. Uthman I. W., Khamashta M. A. Livedo racemosa: a striking dermatological sign for the antiphospholipid syndrome. J. Rheumatol., 2006; 33(12): 2379-82.

- Desailloud R., Papo T., Vaneecloo S., Gamblin C., Vanhille P., Piette J. C. Acalculous ischemic gallbladder necrosis in the catastrophic antiphospholipid syndrome. Arthritis. Rheum., 1998; 41: 1318-20.
- Papo T., Le Thi Huong D., Godeau P., Piette J. C. Pancre- atitis and systemic diseases. Gastroenterol. Clin. Biol., 1997; 768-75.
- Okano K., Oshima M., Kakinoki K., Dobashi H., Suzuki Y. Catastrophic antiphospholipid syndrome presenting with a splenic rupture. Surgery, 2011; 150(5): 1012-4.
- 17. Pengo V., Tripodi A., Reber G., Rand J. H., Ortel T. L., Galli M., De Groot P. G., Update of the guidelines for lupus anticoagulant detection. Subcommittee Lupus Anticoagulant/ Antiphospholipid Antibody of the Scientific and Standardisation Committee of the International Society on Thrombosis and Haemostasis. J. Thromb. Haemost., 2009; 7(10): 1737-40.
- 18. Amoura Z., Costedoat-Chalumeau N., Veyradier A., Wolf M., Ghillani-Dalbin P., Cacoub P., Meyer D., Piette J. C. Thrombotic thrombocytopenic purpura with severe adamts-13 deficiency in two patients with primary antiphospholipid syndrome. Arthritis Rheum., 2004; 50: 3260-4.
- Lasne D., Saffroy R., Bachelot C., Vincenot A., Rendu F., Papo T., Aiach M., Piette J. C. Tests for heparin-induced thrombocytopenia in antiphospholipid syndrome. Br. J. Haematol., 1997; 97: 939.
- 20. Avcin T., Toplak N. Antiphospholipid antibodies in response to infection. Curr. Rheumatol. Rep., 2007; 9: 212-8.
- Wenzel C., Stoiser B., Locker G. J., Laczika K., Quehenberger P., Kapiotis S., Frass M., Pabinger I., Knöbl P. Frequent development of lupus

- anticoagulants in critically ill patients. Crit. Care Med., 2002; 30: 763-70.
- 22. Pengo V., Biasiolo A., Gresele P., Marongiu F., Erba N., Veschi F., Ghirarduzzi A., de Candia E., Montaruli B., Testa S., Barcellona D., Tripodi A. Participating Centres of Italian Federation of Thrombosis Centres (FCSA), Sur- vey of lupus anticoagulant diagnosis by central evaluation of positive plasma samples. J. Thromb. Haemost., 2007; 5: 925-30.
- 23. Asherson R. A., Cervera R., Piette J. C., Font J., Lie J. T., Burcoglu A., Lim K., Muñoz-Rodríguez F. J., Levy R. A., Boué F., Rossert J., Ingelmo M. Catastrophic anti-phospholipid syndrome. Clinical and laboratory features of 50 patients. Medicine (Baltimore), 1998; 77: 195-207.
- 24. Bucciarelli S., Espinosa G., Cervera R. The caps registry: Morbidity and mortality of the catastrophic antiphospholipid syndrome. LUPUS, 2009; 18: 905-12.
- 25. Cervera R. CAPS registry. LUPUS, 2012; 21(7): 755-7.
- 26. Khamashta M. A., Cuadrado M. J., Mujic F., Taub N. A., Hunt B. J., Hughes G. R. The management of thrombosis in the antiphospholipid-antibody syndrome. N. Engl. J. Med., 1995; 332: 993-7.
- 27. Bortolati M., Marson P., Fabris F., Pengo V., Facchinetti M., De Silvestro G., Ruffatti A. Recovery from catastrophic antiphospholipid syndrome by a plasma exchange procedure. Autoimmun. Rev., 2009; 8: 297-301.
- 28. Zar T., Kaplan A. A. Predictable removal of anticardiolipin antibody by therapeutic plasma exchange (tpe) in CAPS. Clin. Nephrol., 2008; 70: 77-81.
- Neuwelt C. M., Daikh D. I., Linfoot J. A., Pfister D. A., Young R. G., Webb R. L., London S. S., Asherson R. A. Catastrophic antiphospholipid syndrome. Arthritis Rheum., 1997; 40: 1534-9.

- 30. Boura P., Papadopoulos S., Tselios K., Skendros P., Dioritou O., Malamis G., Makris P., Lefkos N. Intracerebral hemorrhage in a patient with sle and catastrophic antiphospholipid Syndrome (Caps): Report Of A Case. Clin. Rheumatol., 2005; 24: 420-4.
- 31. Bucciarelli S., Espinosa G., Cervera R., Erkan D., Gómez- Puerta J. A., Ramos-Casals M., Font J., Asherson R. A. European Forum on Antiphospholipid Antibodies, Mortality in the catastrophic antiphospholipid syndrome: causes of death and prognostic factors in a series of 250 patients. Arthritis Rheum., 2006; 54(8): 2568-76.
- 32. Bayraktar U. D., Erkan D., Bucciarelli S., Espinosa G., Asherson Catastrophic Antiphospholipid Syndrome Project Group, The clinical of catastrophic spectrum antiphospholipid in syndrome absence and presence of lupus. J. Rheumatol., 2007; 34: 346-52.
- 33. Erre G. L., Pardini S., Faedda R., Passiu G. Effect of rituximab on clinical and laboratory features of antiphospho-lipid syndrome: a case report and a review of literature. LUPUS, 2008; 17(1): 50-5.
- 34. Espinosa G., Berman H., Cervera R. Management of refractory cases of catastrophic antiphospholipid syndrome. Autoimmun. Rev., 2011; 10: 664-8.
- 35. Erkan D., Vega J., Ramon G., Kozora E., Lockshin M. D. A pilot open label phase II trial of rituximab for non-criteria manifestations of antiphospholipid syndrome. Rheum. Arthritis, 2013; 65(2): 464-71.
- 36. Berman H., Rodríguez-Pintó I., Cervera R., Morel N., Costedoat-Chalumeau N., Erkan D., Shoenfeld Y., Espinosa G. Catastrophic Antiphospholipid Syndrome (CAPS) Registry Project Group (European Forum on Antiphospholipid Antibodies), in the catastrophic Rituximab use antiphospholipid syndrome: Descriptive

- analysis of the CAPS registry patients receiving rituximab. Autoimmun. Rev., 2013; 12(11): 1085-90.
- 37. Lonze B. E., Singer A. L., Montgomery R. A. Eculizumab and renal transplantation in a patient with caps. N. Engl. J. Med., 2010; 362(18): 1744-5.
- 38. Asherson RA. The Catastrophic Antiphospholipid (Asherson's) Syndrome. Autoimmunity Reviews, 2005; 5: 48-54.