# **Case Report**

# Unusual presentation of a case of intra cystic papillary carcinoma of breast

# Gupta Prachi<sup>1\*</sup>, Joshi N<sup>2</sup>, Nag B.P.<sup>3</sup>, Yadav M.L.<sup>3</sup>, Mathur Abha<sup>3</sup>

<sup>1</sup>PG Resident, <sup>2</sup>Professor and Head, <sup>3</sup>Professor

Department of Pathology, Mahatma Gandhi University of Medical Sciences and Technology, Jaipur, Rajasthan, India

\*Corresponding author email: drprachigupta@gmail.com

IAIM	International Archives of Integrated Medicine, Vol. 4, Issue 5, May, 2017.	
	Copy right © 2017, IAIM, All Rights Reserved.	
	Available online at <u>http://iaimjournal.com/</u>	
	ISSN: 2394-0026 (P)	ISSN: 2394-0034 (O)
	<b>Received on:</b> 14-03-2017	Accepted on: 19-03-2017
	Source of support: Nil	Conflict of interest: None declared.
How to cite this article: Gupta P, Joshi N, Nag B.P., Yadav M.L., Mathur A. Unusual presentation of		
a case of intra cystic papillary carcinoma of breast, IAIM, 2017; 4(5); 140-142.		

#### Abstract

The term "intra cystic papillary ductal carcinoma in situ", has recently changed and is now more appropriately referred to as "intra cystic papillary carcinoma" constituting only 0.5% to 1% of all breast cancers. Herein, we discuss an unusual case of intra cystic in situ papillary carcinoma of breast in a postmenopausal woman, the diagnosis of which was made on histopathology. So careful histopathological evaluation is the mainstay to arrive at the correct diagnosis to avoid untoward complications related to under diagnosis and/ over diagnosis.

#### Key words

In situ papillary carcinoma, Histopathology.

#### Introduction

The term "intra cystic papillary ductal carcinoma in situ", has recently changed and is now more appropriately referred to as "intra cystic papillary carcinoma" constituting only 0.5% to 1% of all breast cancers.

#### **Case report**

A 71-year-old post-menopausal female presented with a well-circumscribed swelling in the left lower outer quadrant of left breast measuring 3 cm in diameter. The lump was freely mobile and fixed to skin and deeper tissue. not Mammography showed a circumscribed mass in with partially obscured breast margins. Sonography showed a cystic mass with internal echoes without posterior acoustic shadowing. All hematological parameters were within normal limits. We discuss an unusual case of IPC of breast in a postmenopausal woman in sharp contrast with the clinic-radiological diagnosis (Figure – 1, 2, 3).

Gupta P, Joshi N, Nag B.P., Yadav M.L., Mathur A. Unusual presentation of a case of intra cystic papillary carcinoma of breast. IAIM, 2017; 4(5): 140-142.

**Figure - 1:** Gross specimen showing intracystic papillary lesion.

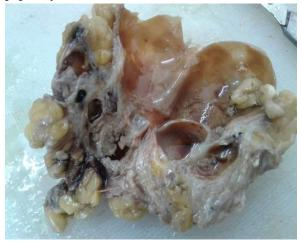

**Figure - 2**: In situ papillary carcinoma of breast.

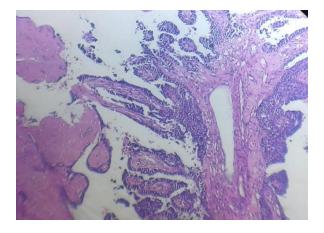

## Discussion

Intra cystic papillary carcinoma (IPC) is an uncommon breast cancer constituting only 0.5% to 1% of all breast cancers [1]. Benign and malignant papillary lesions of the breast can be very difficult to distinguish on cytology [2, 3]. It is said to occur more frequently among whites and postmenopausal women [2]. Papillary lesions of breast have been evaluated in a wide spectrum ranging from intra ductal papilloma to in situ papillary carcinoma of breast and invasive papillary carcinoma [3, 4].

In view of the desmoplasia often surrounding these lesions, the distinction between in situ and invasive papillary carcinoma can be very difficult to make. Therefore, IPC had been divided it into three subgroups which seem to correlate with the prognosis: IPC alone, IPC plus DCIS and IPC with invasion [5]. In this manner, the term "papillary DCIS" would refer to a more diffuse process that involves multiple ducts as opposed to a localized lesion [5].

**Figure - 3:** Showing intraductal papillary and solid pattern.

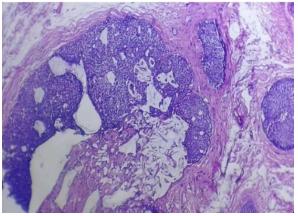

However, variations exist on ultrasounds from intra ductal lesions associated with ductal dilatation and a predominantly solid pattern with the intra ductal or intra cystic mass totally filling the duct [6].

Grabowski, et al. [7] published the largest series in the literature with 917 patients, and stated that classification of IPC as in situ or invasive did not have a clinical significance, with excellent prognoses in both types. In addition, they advocated the treatment of all IPCs as DCIS.

Fayanju, et al. [8] reported that adjuvant radiotherapy and hormonotherapy would reduce the risk of local recurrence in patients with DCIS under the age of 50 or those with micro invasion.

In conclusion, IPC of the breast should be kept in mind especially in post-menopausal patients with clinically or radiologically suspicious breast cysts, and biopsy and local excision should be considered. Although there is not any standard approach for patients with this diagnosis, each patient must be evaluated for surgery and should be individually assessed in terms of adjuvant therapy. Gupta P, Joshi N, Nag B.P., Yadav M.L., Mathur A. Unusual presentation of a case of intra cystic papillary carcinoma of breast. IAIM, 2017; 4(5): 140-142.

## References

- Solorzano CC, Middleton LP, Hunt KK, Mirza N, Meric F, Kuerer HM, Ross MI, Ames FC, Feig BW, Pollock RE, Singletary SE, Babiera G. Treatment and outcome of patients with intra cystic papillary carcinoma of the breast. Am J Surg., 2002; 184: 364-368.
- Fisher ER, Palekar AS, Redmond C, Barton B, Fisher B. Pathologic findings from the National Surgical Adjuvant Breast Project (protocol no. 4). VI. Invasive papillary cancer. Am J Clin Pathol., 1980; 73: 313-322.
- Reid-Nicholson MD, Tong G, Cangiarella JF, Moreira AL. Cytomorphologic features of papillary lesions of the male breast: a study of 11 cases. Cancer, 2006; 108: 222-230.
- 4. Dawson AE, Mulford DK. Benign versus malignant papillary neoplasms of the breast. Diagnostic clues in fine needle

aspiration cytology. Acta Cytol., 1994; 38: 23-28.

- Collins LC, Carlo VP, Hwang H, Barry TS, Gown AM, Schnitt SJ. Intracystic papillary carcinomas of the breast: Are evaluation using a panel of myoepithelial cell markers. Am J Surg Pathol., 2006; 30: 1002-1007.
- Blaumeiser B, Tjalma WA, Verslegers I, De Schepper AM, Buytaert P. Invasive papillary carcinoma of the male breast. Eur Radiol., 2002; 12: 2207-2210.
- Grabowski J, Salzstein SL, Sadler GR, Blair S. Intracystic papillary carcinoma: a review of 917 cases. Cancer, 2008; 113:916–920.
- Fayanju OM, Ritter J, Gillanders WE, Eberlein TJ, Dietz JR, Aft R, Margenthaler JA. Therapeutic management of intracystic papillary carcinoma of the breast: The roles of radiation and endocrine therapy. Am J Surg., 2007; 194: 497–500.