Original Research Article

Pulmonary Arterial Enlargement is Associated with Acute Chest Pain in Patients without Coronary Artery Disease

Mallapu Gangadhara Reddy¹, P. Sivaramakrishna^{2*}

¹Associate Professor, ²Assistant Professor

Department of Pulmonology, Sree Balaji Medical College and Hospital, Chromepet, Chennai, Tamil Nadu, India

*Corresponding author email: drsrkrishna@gmail.com

	International Archives of Integrated Medicine, Vol. 5, Issue 6, June, 2018.			
	Copy right © 2018, IAIM, All Rights Reserved.			
IAIM	Available online at <u>http://iaimjournal.com/</u>			
	ISSN: 2394-0026 (P)	ISSN: 2394-0034 (O)		
	Received on: 11-02-2018	Accepted on: 02-03-2018		
	Source of support: Nil	Conflict of interest: None declared.		
How to cite this article: Mallapu Gangadhara Reddy, P. Sivaramakrishna. Pulmonary Arterial				

Enlargement is Associated with Acute Chest Pain in Patients without Coronary Artery Disease. IAIM, 2018; 5(6): 38-43.

Abstract

Background: Pulmonary hypertension (PH) is an uncommon cause for chest pain in patients without significant coronary artery disease (CAD). Therefore, we studied the association between chest pain, right ventricular dimensions (RVDs), and PA size on coronary coronary tomographic angiography (CCTA).

Materials and methods: It was a prospective study done from the February 1, 2015 to August 31, 2015. Total of 98 patients were identified, 67 in the chest pain and 31 in the non-chest pain group. **Results:** Patients with chest pain without CAD showed markedly dilated right atrial and ventricular chambers compared with standard parameters. PAD was measured as 24.81 ± 0.47 mm in the chest pain group and 21.91 ± 0.41 mm in the control group (P < 0.05). Odds ratio between chest pain and a significantly higher PAD was 10.11 (2.76-41.91, P < .05), 10.33 (2.15-61.41, P < .05) after adjusting for age, sex, BMI, history of HTN, HLP, CHF, COPD, OSA, and smoking. The chest pain group had an RAD1 of 47.19 ± 0.61 mm, RAD2 of 43.83 ± 1.79 mm, RVD1 of 37.91 ± 0.75 mm, RVD2 of 30.87 ± 0.73 mm, and RVD3 of 60.31 ± 1.1 mm. Based on the existing echocardiographic reference ranges, these measures fall within the upper limits of normal range. When comparing chest pain vs non-chest pain group, respectively, the mean RAD2 measured 39.98 ± 0.73 mm vs 33.78 ± 1.13 mm (P = .005), and the mean RVD2 measured 30.87 ± 0.73 mm vs 26.71 ± 1.73 (P = .03).

Conclusion: In patients presenting with chest pain without CAD on CCTA, there is a strong association between the presence of chest pain and enlarged PAD.

Key words

Coronary artery disease (CAD), Computerized coronary tomographic angiography (CCTA), Pulmonary artery.

Introduction

Pulmonary artery (PA) enlargement is now following increasing trend dragging medical attention. Identification of PA enlargement on computed tomography (CT) of the chest done to assess patients with nonspecific cardiorespiratory symptoms which can raise the possibility of pulmonary hypertension. Earlier detection of PH improves outcomes and timely treatment [7]. Therefore, screening is done using combination of echocardiographic, pulmonary function tests and radiologic non-invasive techniques [1], before proceeding to the invasive yet confirmatory right heart (RH) catheterization. With the radiological advancements in computed tomographic (CT) scan to predict the presence of PH provide a potential for non-invasive methods for the diagnosis of the disease [2-4].

Latest statistics suggest that in India, there are roughly 30 million heart patients and two lakh surgeries are being performed every year. Chest pain is making it the most common complaint nationwide [5]. Patients presenting to the ED with chest pain constitute an important diagnostic challenge so coronary artery disease (CAD) can be ruled out by computerized coronary tomographic angiography (CCTA) based on evidence presented in clinical studies such as Rule Out Myocardial Infarction/Ischemia Computer Assisted Using Tomography (ROMICAT) trial [2]. Pulmonary hypertension (PH) is not a common cause of chest pain accompanying dyspnoea, which resembles angina pectoris in many presentation in location of pain, radiation, intensity, quality, such similarities can lead to misdiagnosis of CAD [3, 4]. Therefore, this study was conducted to investigate the relationship between chest pain and radiologic parameters associated with Pulmonary hypertension and such as pulmonary enlargement and right-sided cardiac morphology.

Materials and methods

It was a prospectively study conducted in Sree Balaji Medical College and Hospital from the February 1, 2015 to August 31, 2015. The study protocol was approved by the institutional review board.

The study population was categorized into 2 groups: chest pain and non-chest pain (control) groups.

Inclusion criteria for the chest pain group were presented with chest pain, age >18 years, and underwent CCTA showing absence of obstructive CAD (defined as >50% coronary stenosis) and absence of detectable pulmonary embolism.

The non-chest pain group included patients with absence of chest pain or cardiopulmonary symptoms at initial presentation, age >18 years, and received CT chest.

Exclusion criteria for both groups: Patients less than 18 years of age or patients with prior history of obstructive CAD, coronary artery bypass surgery, percutaneous intervention, or acute coronary syndromes.

There was a total of 98 patients identified, including 67 in the chest pain and 31 in the nonchest pain group. Demographic and baseline characteristics collected include age, sex, race, body mass index (BMI), baseline left ventricular ejection fraction, past medical history of medical conditions including congestive heart failure (CHF), hypertension (HTN), hyperlipidaemia (HLP), chronic obstructive pulmonary disease (COPD), OSA, and smoking. Presence of electrocardiographic (ECG) evidence of RH strain was also obtained in the chest pain group including P-pulmonale, RV hypertrophy, right

bundle branch block, RV conduction delay (RVCD), and right axis deviation.

Computerized coronary tomographic angiography image data include PA size, and diastolic right atrial dimension (RAD) and RV dimension (RVD). The CT chest of control group was used to measure PA size using similar methods.

Statistical analyses were performed using SAS 9.4. Comparisons between chest pain and nonchest pain groups were done using contingency tables, χ^2 test for dichotomous variables, and 2tailed *t*-test for continuous variables. *P* value of <.05 was considered to be statistically significant.

Results

There was a total of 98 patients participated in study 67 in the chest pain and 31 in the non-chest pain group. The demographic characteristics of the study participants in chest pain and non-chest pain groups were listed as per **Table - 1**. The chest pain group had a significantly higher BMI (P = .001), were more likely to have a history of HTN (P < .001), hyperlipidemia; (P = .03), and smoking (P < .001).

Table - 1: Demographic characteristics of the study population.

Characteristics	Symptoms		P value
	With chest pain (n = 67)	Without chest pain (n = 31)	
Age	48.98 ± 0.99	51.96±1.35	0.45
Sex, %			
Male	40	44	0.63
Female	60	56	
systolic blood pressure	138 ± 8.45	132±7.45	0.13
diastolic blood pressure	86± 2.03	85±2.16	0.92
BMI	31 ± 0.97	27 ± 0.88	.001*
History of HTN, %	55	18	.001*
History of HLP, %	25	7	.03*
History of CHF, %	1.1	0	0.57
History of COPD, %	11	1	0.007*
Smoking history, %	39	3	.0003*

(HTN - hypertension; HLP - hyperlipidaemia; CHF - congestive heart failure; COPD - chronic obstructive pulmonary disease; OSA - obstructive sleep apnoea)

Pulmonary artery enlargement i.e. dilatation was significantly greater in the chest pain group, even after adjusting for the sex differences. The overall mean PAD was measured as 24.81±0.47 mm in the chest pain group and 21.91 ± 0.41 mm in the control group (P < 0.05). Odds ratio between chest pain and a significantly higher PAD was 10.11 (2.76-41.91, P < .05), 10.33 (2.15-61.41, P < .05) after adjusting for age, sex, BMI, history of HTN, HLP, CHF, COPD, OSA, and smoking (Figure - 1). The chest pain group had an RAD1 of 47.19 ± 0.61 mm, RAD2 of 43.83 ± 1.79 mm,

 37.91 ± 0.75 mm, RVD1 of RVD2 of 30.87±0.73 mm, and RVD3 of 60.31±1.1mm. on the existing echocardiographic Based reference ranges, these measures fall within the upper limits of normal range. When comparing chest pain vs non-chest pain group, respectively, the mean RAD2 measured 39.98 ± 0.73 mm vs $33.78 \pm 1.13 \text{ mm}$ (*P* = .005), and the mean RVD2 $30.87 \pm 0.73 \text{ mm}$ measured VS 26.71 ± 1.73 (P = .03). The rest of the RV measurements, as outlined in were not found to be significantly different between the 2 groups (Table - 2).

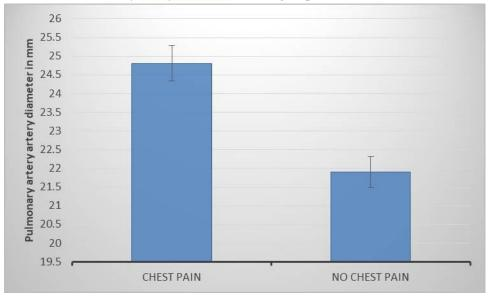

Figure - 1: Pulmonary artery diameter in both groups.

Table - 2: The mean PAD, RVD, and RAD of the study participants compared between chest pain vs
non-chest pain groups.

Radiographic measures, mm,	With chest pain	Without chest pain	Value
±SEM	(n = 67)	(n=31)	
PAD	24.81 ± 0.47	21.91 ± 0.41	< 0.05*
RAD1	47.19 ± 0.61	43.83 ± 1.79	0.08
RAD2	39.98 ± 0.73	33.78±1.13	.005*
RVD1	37.91 ± 0.75	34.71 ± 1.6	0.21
RVD2	30.87±0.73	26.71±1.73	.03*
RVD3	60.31±1.1	55.45 ± 2.87	0.09

PAD - pulmonary artery diameter; RAD - right atrial dimension; RVD - right ventricular dimension. RAD1 is a maximal RA cavity diameter measured parallel to tricuspid annulus.

RAD2 is the maximal RA diameter measured perpendicular to the tricuspid annulus.

RVD1 is a basal diastolic diameter of RV cavity at the level of tricuspid annulus.

RVD2 is the mid-RV cavity diastolic diameter.

RVD3 is a measurement of longitudinal extent of RV cavity that extends perpendicularly from tricuspid annulus to the RV apex.

Discussion

The results of our study demonstrate an association between the presence of acute chest pain and enlarged PA dimensions. In agreement with previously reported studies. Evaluation of RV has also shown elevated diastolic chamber dimensions in patients presenting with acute chest pain and without obstructive CAD on CCTA. Furthermore, the association between the chest pain of possibly non-coronary cause and enlarged main pulmonary dimensions was clearly

discernible, even after correcting for potential confounding variables including age, sex, BMI, history of HTN, HLP, CHF, COPD, and history of smoking [6, 7].

Many of the acute chest pain patients that present to the ED with low-to-intermediate probability of CAD which are ultimately ruled out by CCTA are left without an explanation to their clinical symptom or left with an umbrella diagnosis of "non-cardiac chest pain" at disposition. Our

study results illustrate the potential that a portion of these patients' acute chest pain may be related to the increased RH dimensions, especially PAD. Although PAD is not the gold standard method of diagnosing PH, it can serve as a screening tool to identify patients that are high risk for developing PH, thus leading to an earlier diagnosis and identification of the underlying causes, such as OSA. Multiple prior studies have shown that an increased PA size is associated with PH with a specificity of up to 100% [2-7]. One limitation to the outcome of our study is that the chest pain group had an average PAD of 25.92 ± 0.43 mm. However, most studies showing a high specificity for predicting PH using PAD used higher cut offs [8, 9].

Many studies like Kuriyama K, et al. [10] proved that non-invasive measurement of the diameter of pulmonary arteries, it can be of value in detecting pulmonary hypertension and estimating mean pulmonary artery pressure.

Burger IA, et al. [11] has showed that main pulmonary artery diameter from low-dose unenhanced multi-slice CT reliably predicts pulmonary hypertension, providing an important added clinical value from attenuation correction (AC) of single-photon emission computed tomography (SPECT) myocardial perfusion imaging (MPI). Ng CS, et al. [12] studied on diameters of the main pulmonary artery and of the ascending aorta (rPA), as assessed on computed tomography (CT), is predictive of pulmonary arterial hypertension. Mahammedi A, et al. [13] studied relationship between pulmonary artery diameter (PAD) as measured on computed tomography (CT) and pulmonary artery pressure (PAP) with the specific goal of assessing the reliability of various measurements on high-resolution chest CT as predictors of pulmonary hypertension (PH).

Although there are multiple causes of PH in the chest pain group (WHO groups I-V), our study examines potential contributory variable for the increased PAD and acute chest pain. This is illustrated by the significant differences in RV and proximal PA dimensions in the chest pain vs non-chest pain groups. Although we attempted to exclude patients with pulmonary emboli as a confounding variable, small pulmonary emboli not detected on CCTA may still be an underlying cause of PH in the chest pain group.

Conclusion

There is a strong association between the presence of chest pain and enlarged PAD. The results of his novel study highlight the possibility of PH as potential contributors of acute chest pain in patients without obstructive CAD. Further studies using gold standard methods of diagnosing PH are encouraged to demonstrate the direct association between chest pain and these diseases in patients ruled out for obstructive CAD, with the potential for their early detection and treatment.

References

- Galie N, Humbert M, Vachiery JL, et al. 2015 ESC/ERS guidelines for the diagnosis and treatment of pulmonary hypertension: the joint task force for the diagnosis and treatment of pulmonary hypertension of the European Society of Cardiology (ESC) and the European Respiratory Society (ERS), endorsed by Association for European Paediatric and Congenital Cardiology (AEPC), International Society for Heart and Lung Transplantation (ISHLT). Eur Heart J., 2016; 37: 67–119.
 - Chen X, Liu K, Wang Z, et al. Computed tomography measurement of pulmonary artery for diagnosis of COPD and its comorbidity pulmonary hypertension. Int J Chron Obstruct Pulmon Dis., 2015; 10: 2525–2533.
 - Corson N, Armato SG, Labby ZE, III, Straus C, Starkey A, Gomberg-Maitland M. CT-based pulmonary artery measurements for the assessment of pulmonary hypertension. Acad Radiol., 2014; 21: 523–530.

- Hoffmann U, Truong QA, Schoenfeld DA, et al. Coronary CT angiography versus standard evaluation in acute chest pain. N Engl J Med., 2012; 367: 299– 308.
- 5. McCaig LBC. National hospital ambulatory medical care survey: 2003 emergency department summary. In: Centers for Disease Control and Prevention, ed. Advance Data from Vital and Health Statistics. Atlanta, GA: Centers for Disease Control and Prevention; 2005; 1-38.
- Loui WS, Blackshear JL, Fredrickson PA, Kaplan J. Obstructive sleep apnea manifesting as suspected angina: report of three cases. Mayo Clin Proc., 1994; 69: 244–248.
- 7. Rudski LG, Lai WW, Afilalo J, et al. Guidelines for the echocardiographic assessment of the right heart in adults: a report from the American society of echocardiography endorsed by the European association of echocardiography, a registered branch of the European society of cardiology, and the Canadian society of echocardiography. J Am Soc Echocardiogr., 2010; 23: 685-713.
- Edwards PD, Bull RK, Coulden R. CT measurement of main pulmonary artery diameter. Br J Radiol., 1998; 71: 1018– 1020.
- 9. Rajaram S, Swift AJ, Capener D, et al. Comparison of the diagnostic utility

of cardiac magnetic resonance imaging, computed tomography, and echocardiography in assessment of suspected pulmonary arterial hypertension in patients with connective tissue disease. J Rheumatol., 2012; 39: 1265–1274.

- Kuriyama K, Gamsu G, Stern RG, Cann CE, Herfkens RJ, Brundage BH. CTdetermined pulmonary artery diameters in predicting pulmonary hypertension. Invest Radiol., 1984; 19: 16–22.
- Burger IA, Husmann L, Herzog BA, et al. Main pulmonary artery diameter from attenuation correction CT scans in cardiac SPECT accurately predicts pulmonary hypertension. J Nucl Cardiol., 2011; 18: 634–641.
- Ng CS, Wells AU, Padley SP. A CT sign of chronic pulmonary arterial hypertension: the ratio of main pulmonary artery to aortic diameter. J Thorac Imaging., 1999; 14: 270–278.
- Mahammedi A, Oshmyansky A, Hassoun PM, Thiemann DR, Siegelman SS. Pulmonary artery measurements in pulmonary hypertension: the role of computed tomography. J Thorac Imaging., 2013; 28: 96–103.