Original Research Article

A study on the effectiveness of Tzanck smear to diagnose the vesiculobullous lesions in comparison with histopathology

B. Lakshminarayana¹, Rammohan^{2*}, G. Saisoumya³, J. Tulasi⁴, V. Srinivaskumar⁵

¹Associate Professor of Pathology, Kakatiya Medical College, Warangal, India

²Assistant Professor of Pathology, Govt. Medical College, Siddipet, India

³Internee, Dr. VRK Medical College, Hyderabad, India

⁴Assistant Professor of Dermatology, Gandhi Medical College, Secunderabad, India

⁵Associate Professor of Pathology, Govt. Medical College, Siddipet, India

*Corresponding author email: **drpeddiram@gmail.com**

in comparison with histopathology. IAIM, 2018; 5(11): 77-83.

	International Archives of Integrated Medicine, Vol. 5, Issue 11, November, 2018. Copy right © 2018, IAIM, All Rights Reserved.		
	Available online at <u>http://iaimjournal.com/</u>		
Jan 1	ISSN: 2394-0026 (P)	ISSN: 2394-0034 (O)	
IAIM	Received on: 03-11-2018	Accepted on: 08-11-2018	
AIN	Source of support: Nil	Conflict of interest: None declared.	
How to cite	this article: B. Lakshminarayana,	Rammohan, G. Saisoumya, J. Tulasi, V.	
Srinivaskumar. A study on the effectiveness of Tzanck smear to diagnose the vesiculobullous lesions			

Abstract

Background: Tzanck smear named after Arnault Tzanck (1886-1954), to evaluate Cytopathology as a quick less invasive method for early diagnosis of bullous lesions.

Aim: To determine the diagnostic value of Tzanck smear in vesiculobullous skin lesions, to evaluate the vesiculobullous lesions and correlating the diagnosis with Tzanck smears and histopathological findings and when required with Immmunoflourescence.

Materials and methods: 565 patients clinically diagnosed as vesico-bullous skin lesions were included in the present study from July 2011 to July 2018 for a period of 7 years. Tzanck smear preparation and biopsy as well as immunoflouresence tests were done in all 565 patients.

Results: Out of the 565 patients with vesiculo bullous lesions, 297 were males, and 268 were females. The concordant results between cytology and histopathology was observed in majority (92.7%) direct immunoflouresence test was done in some which also confirmed the diagnosis.

Conclusion: The Tzanck smear test is an inexpensive, useful, and an easy diagnostic tool for vesiculo-bullous lesions of skin diseases and can be recommended as a bedside first line investigation.

Key words

Tzanck smear, Vesiculobullous lesions, Immunoflourescence.

Introduction

Tzanck smear was first introduced by Arnault Tzanck (1886-1954) [1, 2]. Tzanck smear was initially used as a tool of diagnostic cytology for vesiculobullous diagnosis of conditions, especially herpes simplex [3, 4]. Later it evolved and using for several other dermatological conditions like immuno bullous disorders, genodermatosis, cutaneous infections, and cutaneous tumours [5]. The Tzanck smear test is an inexpensive, useful, and an easy diagnostic tool for vesiculo-bullous lesions of skin diseases and can be recommended as a bedside first line investigation. But it requires certain amount of skill and experience for accurate interpretation [5]. Presence of acantholytic cells or typical Tzanck-like cells in Tzanck smears can suggest a diagnosis of pemphigus group of diseases. Skin is the largest desquamating organ and though exfoliative cytology is routinely used for diagnosis in other medical and surgical specialties, studies on cutaneous cytology remain limited. Certain studies have been published in Western literature regarding the accuracy and diagnostic reliability of Tzanck smear [5]. However, there is a paucity of studies in Indian literature regarding the utility and limitations of Tzanck smear cytology for different groups of dermatological diseases [5, 6]. The aim of this study is to highlight the potential usefulness and diagnostic pitfalls of Tzanck smear for diagnosis of various vesiculobullous lesions of the skin [3, 7].

A typical Tzanck cell is a large, roundin shape with a hypertrophic nucleus, and abundant basophilic cytoplasm, and a perinuclear halo .The diagnostic value of Tzanck smear in various erosive and vesiculobullous lesions are limited, especially in Indian literature [1, 2, 7]. Although Tzanck smear can aid in establishing the clinical diagnosis with ease and rapidity and can serve as an adjunct to the diagnostic methods [8, 9, 10, 11].

Aim and objectives

- To determine the diagnostic value of Tzanck smear in vesiculobullous skin lesions.
- To evaluate the vesiculobullous lesions and correlating the diagnosis with Tzanck smears and Histopathological findings and when required with Immunoflourescence.

Materials and methods

The study was conducted at Gandhi Hospital with the involvement of both Dermatology and Pathology Departments. Five hundred and sixty five (565) patients clinically diagnosed as vesico-bullous skin lesions were included in the present study from July 2011 to July 2018 for a period of 7 years. Tzanck smear preparation and biopsy as well as immunoflouresence tests were done in all 565 patients.

All Tzanck smears and skin biopsies from the cases with vesiculobullous disorders irrespective of age, sex and associated diseases were included in the study. The exclusion criteria included; Mechanical, thermal, suction and chemical blisters, Metabolic disorders and others e.g. Irritant contact dermatitis, Eczematous dermatitis. The Tzanck smear preparation was done after obtaining consent from the patient, preferably the bulla of less than 3 days duration is preferred because of chances of secondary infections and rupture may be there in the older lesions. The intact roof of the bulla should be incised along one side with a scalpel and folded back, the fluid should be wiped off carefully with a cotton wool, then the floor of the lesion to be scrapped with the scalpel and spread on the glass slide as a thin film and fixed in methanol. Staining can be done with Giemsa stain, Hemacolory or Diff-Quiky, haematoxylin and eosin, Wright methylene blue, Papanicolaou and Toluidine blue. The stained slides are examined under a light microscopy. Acantholysis is a key

phenomenon in various bullous diseases (**Figures – 1 to 18**).

Figure - 1: Proper Tzanck preparation is scraping cells from the floor of the blister.

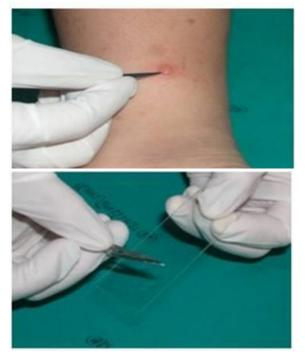

Figure - 2: Acantholytic Cells.

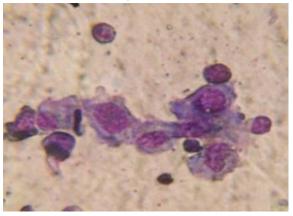

Figure - 3: Herpes simplex 1.

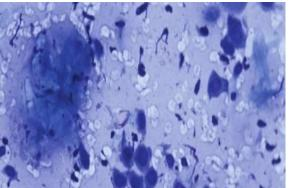

Figure - 4: HPE: H & E section studied reveal virus infected acantholytic keratinocytes, ballooned keratinocytes cells.

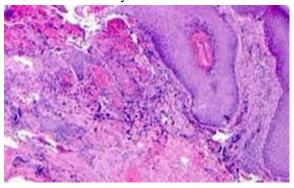

Figure - 5: Multi nucleated giant cells.

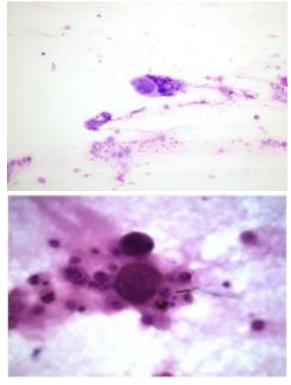

Figure - 6: HPE: H & E section studied show, intra epidermal vesicle. Acantholytic cells – Chicken pox

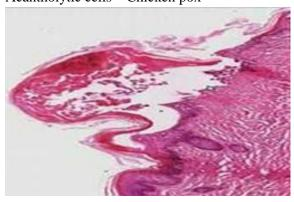

Figure - 7: Multinucleated giant cells and inflammatory cells in necrotic background.

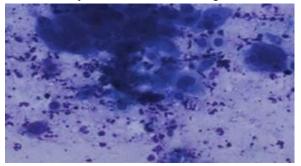

Figure - 8: HPE: Herpes zoster

Intradermal vesicle with balooning degeneration of the cells. Intracellular edema with multinucleated giantcells.

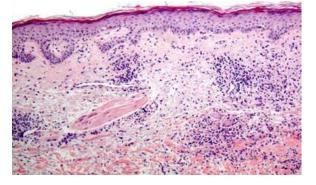

Figure - 9: H & E Section shows intra epidermal bull, acantholytic cells.

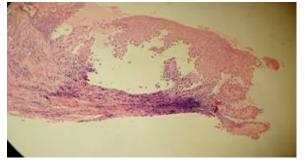

Figure - 10: Pemphigus vulgaris- H & E section shows suprabasal bulla with acantholytic cells.

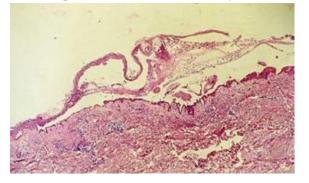

Figure - 11: Direct immunoflourscence - lace like intercellular spaces of keratinocytes and IgG deposition seen in the lower zones.

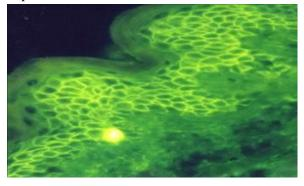

Figure - 12: Direct Immunoflorescence Ig G deposits in all cells of epidermis

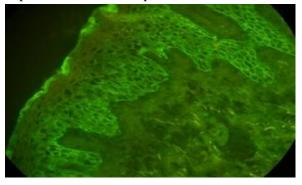

Figure - 13: H & E section shows intact epidermis and sub epidermal bulla.

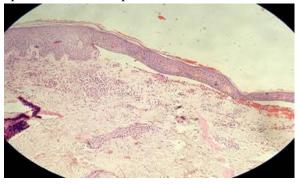

Figure - 14: Linear arrangement of IgG in dermo epidermal junction.

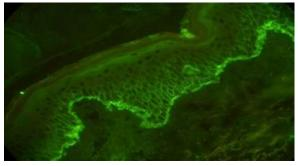

Figure - 15: Tzanck smear: Bullous impetigo – acntholytic cells and plenty of neutrophils.

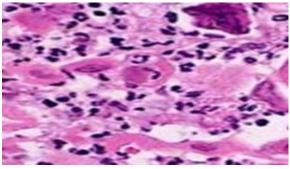

Figure - 16: H & E section shows subepidermal blister with eosinophils and newtrophils, Intraepidermal spongiosis is seen.

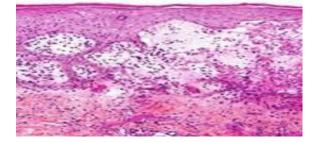

Figure - 17: Linear Ig A dermatosis HPE section shows acanthosis, suprabasal cleft & acantholytic cells

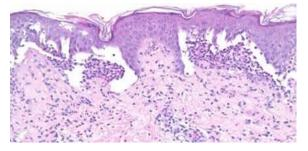

Figure - 18: Direct immunoflourescence shows IgA deposits in linear pattern along the basement membrane

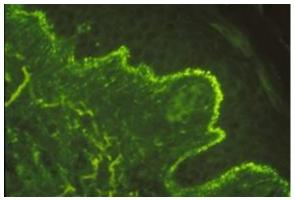

Results

The study included 565 patients, divided into four groups: infections, immunologic disorders, genodermatosis, and spongiotic dermatitis.

Two types of infections were noted; 269 viral and in 68 patients bacterial. Among viral group, Herpes simplex was the most common, seen in 119 (21%) patients, followed by Varicella zoster in 75 (13.2%) patients and herpes Zoster in 65 (11.5%) patients. Cases of bacterial infection included 68 cases of bullous impetigo.

The second group of immunologic disorders was seen in 169 (29.9%) patients. This group consisted of two classes of disorders-pemphigus and its variants diagnosed in 135 (79%) patients and pemphigoid in 34 (21%) cases (**Table - 1**).

Vesiculo bullous lesions	No of patients
Herpes simplex	119
Herpes gestationis	10
Varicella zoster	75
Pemphigus vulgaris	61
Bullous pemphigoid	34
Pemphigus foliaceous	30
Linear IGA Dermatosis	10
Dermatitis herpetiformis	51
Sub cornual pustular	7
dermatosis (SCPD)	
Grovers disease	7
Drug induced bullous	7
pemphigoid	
Bullous impetigo	68

Table - 1: Study groups classification.

Tzanck smear findings

Cytologic examination was performed in all the 565 cutaneous infectious lesions, showing acantholytic cells and multinucleated giant cells. Tzanck smear positivity in the 269 cases of viral infections was 56.7% some showed, ballooning degeneration, and inflammatory cells. Predominently neutrophils were noted in bullous impetigo

Acantholytic cells and few acute and chronic inflammatory cells found in 75% pemphigus lesions from 135 patients. All the lesions were subjected to Histopathological examination by staining with Hematoxylin and Eosin.

Direct Immunoflourescence was done in 105 lesions, Indirect Immunoflourescence was done in 98 lesions. Sex ratio **distribution in various** conditions was as per Table - 2.

<u>**Table - 2**</u>: Sex ratio distribution in various conditions.

Diagnosis – Male to Female ratio			
Herpes simplex	1:1.26		
Varicella zoster	1: 1.152		
Herpes zoster	1: 0.62		
Epidermolysis bullosa	1: 2.15		
Pemphigus vulgaris	1: 1.059		
Bullous pemphigoid	1: 0.78		
Pemphigus foliaceous	1:0.35		
Linear iga Dermatosis	1: 1.34		
Dermatitis herpetiformis	1: 0.46		
Subcorneal pustular dermatosis	1: 1.36		
Grovers disease	1: 1.34		
Drug induced bullous pemphigoid	1: 1.72		
Bullous impetigo	1: 1.63		

Discussion

The Tzanck cells are formed due to the breakage of intercellular bridges between the epidermal cells. The cells are intact without attaching with one another. That results in round cells and formation of bullae or vesicles [1, 2, 8, 12].

The viral infections showed almost 57% positivity with Tzanck smear and confirmed by histopathology and serological tests. Similar results were noted by Durdu, et al. [3], Ozcan, et al. [11], Oranje, et al. reported Tzanck smear positivity 80% [10, 13] when compared with PCR. Sadick, et al. reported 76.9% Tzanck positivity [12]. Solomon, et al. reported 53% sensitivity [14].

All the Pemphigus lesions showed 80% positivity and confirmed by histopathology and

Immunoflourescence, similar results were found in the studies of Blank, et al. [15], Ruocco, et al. [8], Shaheen, et al. [16].

Bullous pemphigoid showed plenty of eosinophills and used as exclusion criteria for pemphigus lesions without Acantholytic cells [1, 2, 3].

Bullous Impetigo lesions showed 88% sensitivity, along with tank cells, neutrophils were also found. Durdu etall also reported the similar results [3].

Over all Tzanck smear positivity observed in 81% of all the 565 vesiculobullous lesions. Which concludes cytomorphologic studies can be of use in screening of most of the vesico bullous lesions. The Concordant results between cytology and histopathology was seen in majority (92.7%) of lesions studied.

Conclusions

Tzanck, if performed skilfully and with perfection in making cytology a fairly sensitive 'patient compliant' technique for rapid diagnosis of bullous skin lesions. The Concordant results between cytology and histopathology was seen in majority (92.7%) of lesions studied.

Direct Immunoflourescence staining on Tzanck smear is a novel technique for the diagnosis of pemphigus. The Tzanck smear test is an inexpensive, useful, and an easy diagnostic tool for vesiculo-bullous lesions of skin diseases.

References

- 1. Elder DE (Ed.), Lever's histopathology of the skin, Tenth Edition, Lippincott Williams and Wilkins, 2008.
- 2. Marluce Bibbo, David C Wilbur. Comprehensive cytopathology, Third Edition, Elsevier, 2000.
- Durdu M, Seçkin D, Baba M. The Tzanck smear test: Rediscovery of a practical diagnostic tool. Skinmed., 2011; 9: 23–32.

- Eryilmaz A, Durdu M, Baba M, Yildirim FE. Diagnostic reliability of the Tzanck smear in dermatologic diseases. Int J Dermatol., 2014; 5(3): 178–86.
- 5. Cordero AA. The man behind the eponym. Arnault Tzanck, his work and times. Am J Dermatopathol., 1985; 7: 121–3.
- Bindu B, Kurien A, Shenoi SD, Prabhu S. Role of slit skin smear examination in cutaneous T-cell lymphomas and other chronic dermatoses. Dermatol Online J., 2006; 12: 2.
- Gupta LK, Singhi MK. Tzanck smear: A useful diagnostic tool. Indian J Dermatol Venereol Leprol., 2005; 71: 295–9.
- Ruocco V, Coscia-Porrazzi L, Pisani M. Reliability of cytodiagnosis in oral pemphigus vulgaris. A study of 30 cases. J Dermatol., 1984; 11: 535–40.
- Calonje E, Brenn T, Lazar A, McKee PH. Acantholytic Disorders: McKee's Pathology of the Skin. Chapter 4. Philadelphia: Elsevier Health Sciences; 2012.
- Oranje AP, Folker E, Choufoer-Habova J, Duivenvoorden JN. Diagnosticvalue of Tzanck smear in herpetic and nonherpetic vesicular and bullous skin disorders in paediatric practice. Acta Derm Venereol., 1986; 66: 127–33.

- 11. Ozcan A, Senol M, Saglam H, Seyhan M, Durmaz R, Aktas E, et al. Comparison of the Tzanck test and polymerase chain reaction in the diagnosis of cutaneous herpes simplex and varicella zoster virus infections. Int J Dermatol., 2007; 46: 1177–9.
- 12. Sadick NS, Swenson PD, Kaufman RL, Kaplan MH. Comparison of detection of varicella-zoster virus by the Tzanck smear, direct immunofluorescence with a monoclonal antibody, and virus isolation. J Am Acad Dermatol., 1987; 17: 64–9.
- Oranje AP, Folkers E. The Tzanck smear: Old, but still of inestimable value. Pediatr Dermatol., 1988; 5: 127– 9.
- Solomon AR, Rasmussen JE, Varani J, Pierson CL. The Tzanck smear in diagnosis of cutaneous herpes simplex. JAMA, 1984; 251: 633–5.
- Blank H, Burgoon CF. Abnormal cytology of epithelial cells in pemphigus vulgaris; a diagnostic aid. J Invest Dermatol., 1952; 18: 213–23.
- Shaheen JA, Haroon TS, Mahmood T, Hussain I. Evaluation of sensitivity of Tzanck smear in pemphigus. J Pak Assoc Derma., 2003; 13: 175–8.